

## PennHIP Report

Referring Veterinarian: Dr Karen Miller	Clinic Name: Buckeystown Veterinary Hospital
Email: buckeystownvet@comcast.net	Clinic Address: 3820 Buckeystown PikePO Box 5
	Buckeystown, MD 21717
	Phone: (301) 698-9930
	Fax:(301) 698-8977

## Patient Information

Client: Regler, April	Tattoo Num:
Patient Name: Hamilton	Patient ID: 9213-1
Reg. Name: CurlyDOODLES P.L. Hamilton	Registration Num: GANA-022401
PennHIP Num: 159979	Microchip Num:
Species: Canine	Breed: GOLDENDOODLE CROSS
Date of Birth: 25 Jul 2020	Age: 12 months
Sex: Male	Weight: 34 lbs/15.4 kgs
Date of Study: 02 Jul 2021	Date Submitted: 20 Jul 2021
Date of Report: 21 Jul 2021	

## Findings

Distraction Index (DI): Right DI = 0.48, Left DI = 0.47.  
 Osteoarthritis (OA): No radiographic evidence of OA for either hip.  
 Cavitation/Other Findings: No cavitation present.

## Interpretation

Distraction Index (DI): The laxity ranking is based on the hip with the greater laxity (larger DI). In this case the DI used is 0.48.

OA Risk Category: The DI is between 0.31 and 0.49. This patient is at mild risk for hip OA.

Distraction Index Chart:



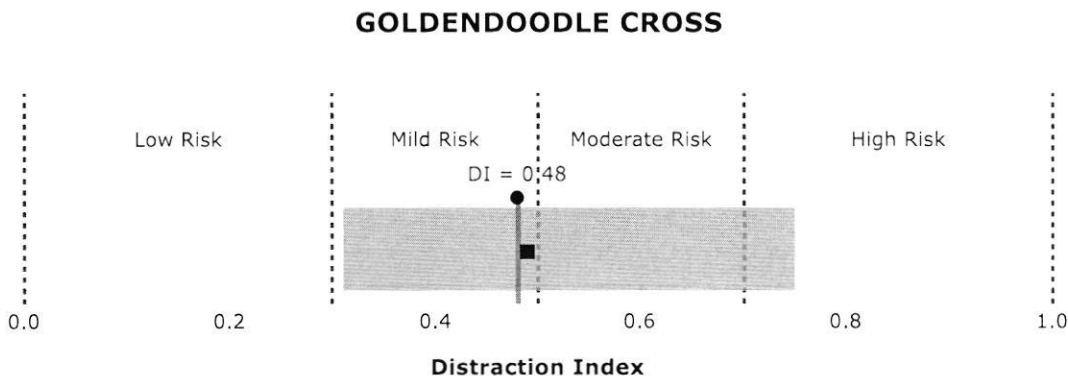

**BREED STATISTICS:** This interpretation is based on a cross-section of 2157 canine patients of the GOLDENDOODLE CROSS breed in the AIS PennHIP database. The gray strip represents the central 90% range of DIs (0.31 - 0.75) for the breed. The breed average DI is 0.49 (solid square). The patient DI is the solid circle (0.48).

**SUMMARY:** The degree of laxity (DI = 0.48) falls within the central 90% range of DIs for the breed. This amount of hip laxity places the hip at a mild risk to develop hip OA. **No radiographic evidence of OA for either hip.**

## PennHIP Report

Referring Veterinarian: Dr Karen Miller	Clinic Name: Buckeystown Veterinary Hospital
Email: buckeystownvet@comcast.net	Clinic Address: 3820 Buckeystown PikePO Box 5
	Buckeystown, MD 21717
	Phone: (301) 698-9930
	Fax: (301) 698-8977

## Patient Information

Client: Regler, April	Tattoo Num:
Patient Name: Hazel	Patient ID: 9213-2
Reg. Name: CurlyDOODLES Princess Hazel	Registration Num:
PennHIP Num: 159977	Microchip Num: 900141000517852
Species: Canine	Breed: GOLDENDOODLE CROSS
Date of Birth: 06 Jan 2021	Age: 6 months
Sex: Female	Weight: 34 lbs/15.4 kgs
Date of Study: 02 Jul 2021	Date Submitted: 20 Jul 2021
Date of Report: 21 Jul 2021	

## Findings

Distraction Index (DI): Right DI = 0.41, Left DI = 0.40.
Osteoarthritis (OA): No radiographic evidence of OA for either hip.
Cavitation/Other Findings: No cavitation present.

## Interpretation

Distraction Index (DI): The laxity ranking is based on the hip with the greater laxity (larger DI). In this case the DI used is 0.41.
OA Risk Category: The DI is between 0.31 and 0.49. This patient is at mild risk for hip OA.
Distraction Index Chart:



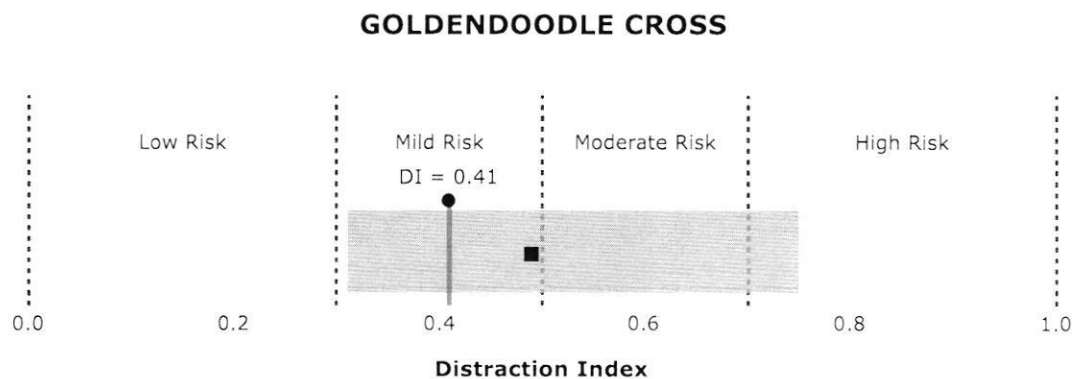

**BREED STATISTICS:** This interpretation is based on a cross-section of 2157 canine patients of the GOLDENDOODLE CROSS breed in the AIS PennHIP database. The gray strip represents the central 90% range of DIs (0.31 - 0.75) for the breed. The breed average DI is 0.49 (solid square). The patient DI is the solid circle (0.41).

**SUMMARY:** The degree of laxity (DI = 0.41) falls within the central 90% range of DIs for the breed. This amount of hip laxity places the hip at a mild risk to develop hip OA. **No radiographic evidence of OA for either hip.**